REVIEW



## The Role of Radiology in Immunotherapy Response Evaluation

## Gülgün ENGİN<sup>1</sup>

<sup>1</sup>İstanbul University, Oncology Institute, Radiology Section, Çapa, İstanbul-*Turkey* 

#### SUMMARY

Radiology plays a crucial role in the evaluation of therapy response in solid tumors. The two initial criteria, which are the WHO and Response Evaluation Criteria in Solid Tumors (RECIST), are insufficient for the assessment of response to immunotherapy. Therefore, recently several immune response criteria, such as immune-related response criteria (irRC), immune-related RECIST (irRECIST), immune RECIST (iRECIST) and immune-modified RECIST (imRECIST), were proposed and applied in clinical trials on immunotherapies. In this review manuscript, more recently defined specific response criteria for immunotherapy, atypical patterns of response to immunotherapy and the imaging of immune-related adverse effects will be presented and discussed.

Keywords: Immunotherapy; immunotherapy management; immunotherapy response; immunotherapy treatment; role of radiology.

Copyright © 2020, Turkish Society for Radiation Oncology

### Introduction

Radiology plays a crucial role in the evaluation of therapy response in solid tumors. The use of response evaluating criteria is significant to standardize and compare the radiological findings in daily practice and clinical trials. The two initial criteria were the World Health Organization WHO) and Response Evaluation Criteria in Solid Tumors (RECIST) are insufficient for the assessment of response to immunotherapy. [1,2] Therefore, recently several immune response criteria, such as immune-related response criteria (irRC), immune-related RECIST (irRECIST), immune RECIST (iRECIST) and immune-modified RECIST (imRECIST), were proposed and applied in clinical trials on immunotherapies.[1,3-5]

In this review manuscript, atypical patterns of response to immunotherapy, more recently defined specific response criteria for immunotherapy and the

Received: March 02, 2020 Accepted: March 03, 2020 Online: September 01, 2020



imaging of immune-related adverse effects will be presented and discussed.

#### **Atypical Response Patterns After Immunotherapy**

Unlike cytotoxic treatment, different response patterns may be seen in immunotherapy (Fig. 1). The duration of the immunotherapy response can be longer than cytotoxic treatment. Moreover, the treatment response may continue to appear after stopping the immunotherapy. These atypical immunotherapy response patterns have been named as prolonged, stable and/or delayed (durable responses) (Fig. 2).[6]

The other atypical response "dissociated response" is defined as the concomitant decrease in some target lesions with increasing in other sites more often in adrenal glands (Fig. 3). This response pattern is analogous to mixed responses seen with chemotherapy and targeted therapy.[6]

Pseudo-progression (PP) is defined as an initial increase in total tumor burden with stability, decreasing

Dr. Gülgün ENGİN İstanbul Üniversitesi Onkoloji Enstitüsü, Radyoloji Birimi, İstanbul-Turkey E-mail: gengin64@gmail.com

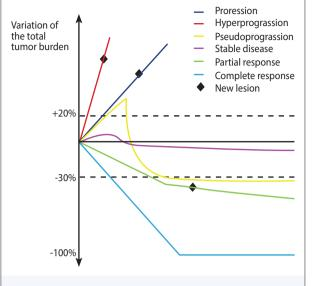

**Fig. 1.** Patterns of the response and progression under immunotherapy.

in size or disappearing during follow-up (Fig. 4).[7] Proposed etiologies for these morphologic changes are inflammation due to the infiltration of tumor by hyperactivated T cells or edema.[7,8]

It is very important to recognize PP from a real progression in order to avoid early cessation of effective treatment and delay in transition to a new treatment line. Immunotherapy should not be discontinued until the progressive disease (PD) is confirmed at least four weeks later follow-up (Fig. 5).

In general, PP incidence does not exceed 10% of the patients treated with immune checkpoint inhibitors[8]. PP has been reported for anti-PD-1, anti-PD-L1, and anti-CTLA-4 agents not only in lung cancer but also in other cancers, such as melanoma, renal cell carcinoma, and bladder cancer. This response pattern may occur in the lymph nodes but is more commonly described in non-nodal sites, such as the kidneys, liver, lungs, peritoneum, adrenal gland, and chest and abdominal wall.[9]

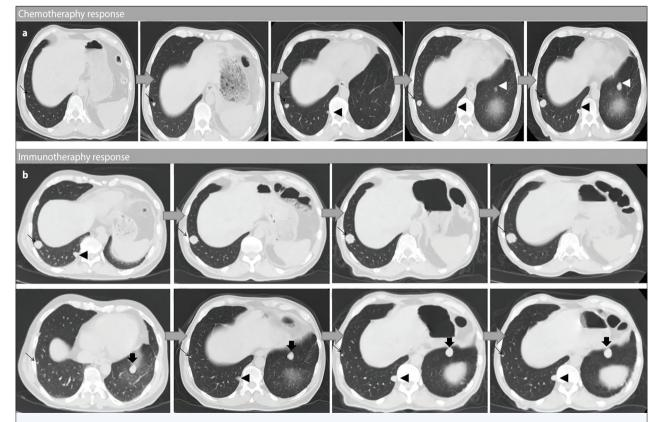

**Fig. 2.** Stable disease after immunotherapy in a 66-year-old male patient with metastatic clear cell renal carcinoma. (a) Before the start of immunotherapy, serial thoracal CT images show the progression of lung metastases with increasing size (arrows) and number (arrowheads) of metastatic nodules at about two years follow up examination. (b) Serial CT images during immunotherapy show bilateral stable lung metastases after four cycles of Nivolumab treatment at one year follow up.

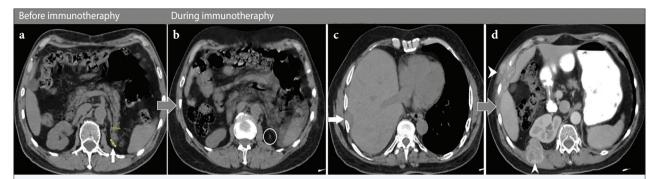

**Fig. 3.** Dissociated disease after immunotherapy in a 60-year-old male patient with operated renal cell carcinoma in the left kidney. (a) Before immunotherapy, abdominal CT image shows a 13 mm residual tumor in the operated left kidney region (arrows). (b, c, d) Serial CT images during immunotherapy show dissociated disease, which is a new metastatic lesion in the liver capsule (arrows) and chest wall (arrow heads) with regression in local recurrence (circle).

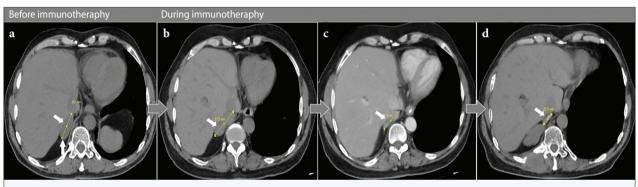

**Fig. 4.** Pseudoprogressive disease after immunotherapy in a 60-year-old male patient with operated renal cell carcinoma in the left kidney. (a) Abdominal CT image taken three months after the operation shows metastasis measured 45 mm in the right adrenal gland (arrow). (b, c, d) Serial CT images during immunotherapy show pseudoprogression of the adrenal lesion (arrows). Seven months after initiation of nivolumab treatment there was an increase in the size of the right adrenal gland metastasis measured 57 mm and then at the 10<sup>th</sup> and 17<sup>th</sup> months follow up scans show gradually decrease in size (57 mm to 41 and then 22 mm in diameter) of the adrenal gland metastasis (arrows).

The more recently defined atypical response pattern is "hyper-progression (HP)", which is an apparent increase in total tumor burden with clinical deterioration. HP was firstly defined by Champiat et al. in 2016 as a  $\geq$ 2-fold increase in tumor growth rate (TGR) in patients with disease progression between baseline and first assessment by RECIST criteria at eight weeks.[10] Kato et al. defined HP as a time to treatment failure <2 months, a 50% increase in tumor burden compared to baseline and an increase in progression pace greater than two-fold (Fig. 6).[11] Potential explanations include oncogenic signaling activation, upregulation of alternative immune checkpoints, or modulation of other protumor immune subsets.[12,13] HP incidence in patients receiving immunotherapy ranges from 4% to 29% in different studies because of variations in the definition of HP in the literature.[10,11,14,15]

HP was not associated with the degree of tumor burden, histologic tumor type, number of metastatic sites, prognostic score, number of previous lines of chemotherapy, or type of prior treatment, whether it was conventional chemotherapy, targeted therapy, or radiotherapy. It was, however, associated with older age (>65 years old) and worsened overall survival (OS).[10]

#### **Immunotherapy Specific Response Criteria**

The comparative definitions of different immunespecific response criteria (irRC, irRECIST, iRECIST and imRECIST) with RECIST 1.1 are summarized in Tables 1 and 2.

#### Immune-related Response Criteria (irRC)

In 2009, immune-related response criteria (irRC) was proposed to evaluate tumor response to immunotherapy, considering the possibility of PP.[3] The main dif-

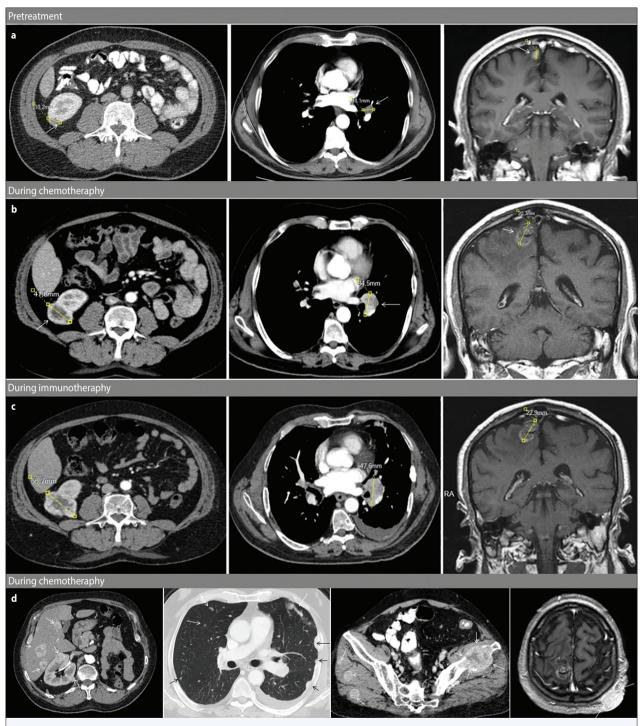

Fig. 5. Progressive disease after immunotherapy in a 52-year-old male patient with metastatic renal cell carcinoma. (a) Before the start of chemotherapy, contrast-enhanced abdominal and thoracic CT and coronal T1-weighted TSE brain MR images show the presence of the tumor in the right kidney (short arrow), left hilar metastatic lymph node (arrowhead) and brain metastasis in the right parietal lobe (long arrow). (b) The disease, which was stable six months after chemotherapy, progressed in the 18<sup>th</sup> month of treatment and thus started to immunotherapy. (c) CT and MR images taken six months after immunotherapy show progressive disease. (d) Progressive disease was confirmed by control imaging taken four weeks later. Multiple metastatic new lesions are seen in the right kidney, liver, lung, pleura, bone, subcutaneous and soft tissues (arrows).

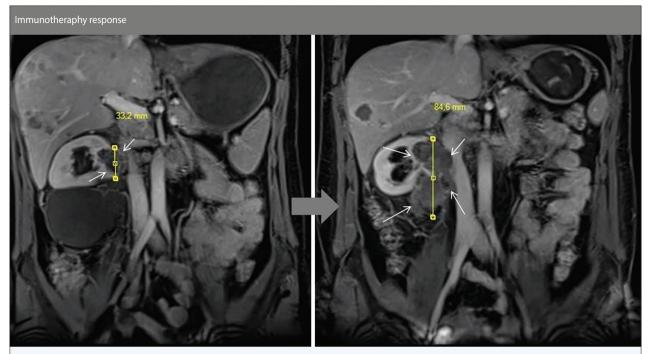

**Fig. 6.** Hyperprogressive disease after immunotherapy in a 30-year-old male patient with metastatic renal carcinoma. Serial coronal reformated contrast-enhanced abdominal CT images before (a) and during (b) immunotherapy show a dramatic increase in the renal tumor size (more than twice) on surveillance imaging approximately six weeks after starting immunotherapy (arrows).

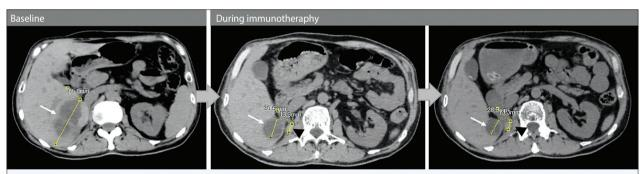

**Fig. 7.** iRECIST and imRECIST evaluation difference. According to IRECIST, while the new target lesion is a progressive disease, imRECIST is considered as a partial response since the new lesion (arrowheads) is included in the total tumor burden (arrow).

ferences between RECIST 1.1 and irRC are that tumor size measurement is bi-dimensional and newly measurable lesions are not automatically classified as "PD" but are added to the total diameter of the target lesions. The definition of the PD requires an increase in total tumor burden to be confirmed at two consecutive imaging stud¬ies at least four weeks apart. Furthermore, 'partial response' is diagnosed after 50% and not after 30% of size reduction. The number of the lesions to evaluate is higher if compared to RECIST 1.1 (up to five per organ, up to 10 visceral *vs.* two per organ, five in total) (Tables 1 and 2).[2,6] Despite these described advancements, several critiques were addressed to irRC criteria. First, the reproducibility of bidimensional assessment is lower if compared with unidimensional assessment; second, large number of target lesions to be measured can be time-consuming; third, lymph nodes assessment is not clearly evaluated.[16,17]

#### Immune-related RECIST (irRECIST)

To obtain a more reproducible and faster reporting system, Nishino et al. are proposed the irRECIST criteria[4], a system based on unidimensional evaluation

RECI	ST 1.1				
Criteria	RECIST 1.1	irRC	irRECIST	iRECIST	imRECIST
Measurement method	Unidimensional (longest diameter for visceral lesions, short diameter for nodal lesions)	Bidimensional longest diameter × the longest perpendicular diameter)	Unidimensional (The same with RECIST 1.1)	Unidimensional The same with RECIST 1.1)	Unidimensional (The same with RECIST 1.1)
Target lesions	≥10 mm (≥15 mm for nodal lesions) (up to 5 lesions) (maximum 2 lesion/organ)	≥5×5 mm per organ (up to 10 visceral and 5 cutaneous ones) (maximum 5 lesion/organ)	The same with RECIST 1.1	The same with RECIST 1.1	The same with RECIST 1.1
Non-target lesions Non- measurable lesions	<10 mm (<15 mm for nodal lesions)	<5×5 mm	The same with RECIST 1.1	The same with RECIST 1.1	The same with RECIST 1.1
New lesions	New lesions are included in the sum of the target lesions at follow-up; result in progressive disease(PD).	New lesions are included in the sum of the target lesions at follow-up; result in pseudoprogressive (PP) disease.	New lesions are included in the sum of the target lesions at follow- up; result in pseudoprogressive (PP) disease.	New lesions are not included in the sum of the target lesions but recorded separately at follow-up, result in unconfirmed progressive disease (iUPD).	New lesions are included in the sum of the target lesions at follow-up; result in pseudoprogressive (PP) disease.

 Table 1.
 The definition of immune-specific response criteria of irRC, irRECIST iRECIST and imRECIST comparison with

 RECIST 1.1
 RECIST 1.1

RECIST: Response evaluation criteria in solid tumors; irRC: Immune-related response criteria; irRECIST: Immune-related RECIST; iRECIST: Immune RECIST; immerecist, interesting

and a lower number of target lesions (five total target lesions with a maximum of two per organ). IrRECIST is basically similar to RECIST 1.1; however, in irRECIST, new lesions are incorporated in the total tumor burden; differently from RECIST 1.1, new lesions do not immediately mean PD. This method allows us to not to discontinue a potentially effective therapy in case of the appearance of new lesions. Confirmatory evaluation of PD is not mandatory; however, confirmation of progression should be recommended for patients with a minimal total tumor burden increase over 20%, particularly during the first 12 weeks of treatment.[4,17]

#### Immune RECIST (iRECIST)

IRECIST are comparable with RECIST 1.1 and irRECIST concerning recommended imaging modalities, definitions of measurable lesions and target lesions. [1] However, in iRECIST, new lesions are not included in the sum of the target lesions but recorded separately at follow-up, result in unconfirmed progressive disease (iUPD). The response categories of iRECIST include iCR (complete response), iSD (stable disease) and iPR (partial response) but also unconfirmed PD (iUPD) and confirmed PD (iCPD) (Tables 1,2). In iCPD, a further increase in the size of previous new lesions (5 mm for the sum of target lesions or any increase in nontarget lesions) or additional new lesions appearance is required at the follow-up.

#### Immune-Modified RECIST (imRECIST)

Unlike iRECIST, in the imRECIST, new lesions are added to the total tumor burden along with the sum of the target lesions when measurable; when not measurable, they are not included in PD assessment (Fig. 7).[5] In addition, progression in nontarget lesions is not defined as PD.

RECIST 1.1.						
	RECIST 1.1	irRC	irRECIST	iRECIST	imRECIST	
Response criteria						
Complete	Disappearance	Disappearance	Disappearance	Disappearance	Disappearance	
response	of all target	of all target	of all target	of all target	of all target	
(CR)	and non-target lesions	and non-target lesions	and non-target lesions	and non-target lesions	and non-target lesions	
Partial	≥30% decrease	≥50% decrease	≥30% decrease	≥30% decrease	≥30% decrease	
response	in total tumor	in total tumor	in total tumor	in total tumor	in total tumor	
(PR)	burden	burden	burden	burden	burden	
	compared	compared	compared with	compared with		
	with baseline	with baseline	baseline	baseline		
				No new lesions		
Stable disease	Neither CR	Neither CR	Neither CR	Neither CR	Neither CR	
(SD)	nor PD	nor PD	nor PD	nor PD	nor PD	
Progressive disease	$\geq$ 20% and $\geq$ 5	≥25 increase in	$\geq$ 20% and $\geq$ 5	≥20% and ≥5	$\geq$ 20% and $\geq$ 5	
(iCPD)	mm increase	the nadir of	mm increase in	mm increase in	mm increase in	
	in the nadir of	the sum of the	the nadir of the	the nadir of the	the nadir of the	
	the sum of the	target lesions	sum of the	sum of the	sum of the	
	target lesions	at least four	target lesions at	target lesions or	target lesions	
		weeks later	least four weeks	new non-target	at least four	
			after and up to 12 weeks	lesion at least four weeks after	weeks after	
			to 12 weeks	and up to eight		
				weeks		
New Lesions	PD	Incorporated	Incorporated in	Not	Incorporated	
		in the sum of	the sum of	incorporated	in the sum of	
		measurements	measurements	in the sum of	measurements	
				measurement		
				(iUPD); becomes		
				iCPD if confirmed		

Table 2 Overview of immune-specific related response criteria of irRC irRECIST iRECIST and imRECIST comparative with

RECIST: Response evaluation criteria in solid tumors; irRC: Immune-related response criteria; irRECIST: Immune-related RECIST; iRECIST: Immune RECIST; imRECIST: Immune-modified RECIST; CR: Complete response; PR: Partial response; SD: Stable disease; PD: Progressive disease; iUPD: Immune unconfirmed progressive disease; iCPD: Immune confirmed progressive disease.

Currently, iRECIST and imRECIST are seen as the most promising criteria for applicability.[10,18,19] However, it is very difficult to draw conclusions about which of the existing criteria is superior because of limited data.[20]

#### Immune-Related Adverse Reactions

Immune checkpoint inhibitors are associated with a unique spectrum of adverse reactions compared with cytotoxic chemotherapy. These immune-related adverse reactions are attributed to induction of the autoimmunity or a pro-inflammatory state and increase in T-cell activation and can in-volve almost every organ system (Table 3).[21]

Many of these reactions do not have radiological manifestations, such as immune-related skin toxicity,

nephritis, ocular and some endocrinopathies which are diagnosed clinically. However, radiologists should be aware of the potential adverse effects, their radiological manifestations and the importance of alerting this to the clinicians who will invariably cease treatment, at least temporarily. Immune-related adverse reactions with radiological findings as follows:

#### **Hypophysitis**

Hypophysitis is inflammation of the anterior lobe of the pituitary gland, which presents with headache, fatigue, dizziness and memory impairment. It typically presents at 6-12 weeks after initiation of anti-CTLA-4 therapy. MRI findings include an enlarged pituitary gland and stalk with variable heterogeneous or homogeneous enhancement.[22]

adverse reactions in each system				
System	Toxicity			
Skin	Rash			
	Pruritis			
	Vitiligo			
Endocrine system	Adrenal insufficiency			
	Hypo/hyperthyroidism			
	Hypophysitis			
	Type 1 diabetes mellitus			
Urinary system	Nephritis			
Hepatobiliary system	Hepatitis			
	Pancreatitis			
Gastrointestinal system	Diarrhoea			
	Enterocolitis			
Lung	Pneumonitis			
	Sarcoid-like reaction			
Central nerve system	Encephalitis			
	Transverse myelitis			
	Guillain Barre			
Musculoskeletal system	Myalgia			
	Arthralgia			
Cardiac system	Pericarditis			
	Arrhythmias Myocarditis			

# Table 3. A table of the more common immune-related adverse reactions in each system

#### Pneumonitis

Pneumonitis is a focal or diffuse inflammation of the lung parenchyma. The median time to onset was 2.8 months after starting therapy. 56% had additional immune-related toxicity. Five radiological subtypes were described.[21] Cryptogenic organizing pneumonia, ground-glass opacities, interstitial, hypersensitivity and pneumonitis not otherwise specified. There are no pathognomonic radiographic features to distinguish ICI-related pneumonitis from pneumonitis of another etiology. Lung biopsies may help clarify in select cases if the underlying etiology is unclear.

#### Sarcoid-Like Reactions

Sarcoid-like reaction is a rare immune-related adverse event that may result in numerous small pulmonary nodules in a perilymphatic distribution (along the bronchovascular bundles and in the subpleural regions) with or without ground-glass opacities and/or mediastinal/hilar lymphadenopathy.[23]

#### Colitis

Typical clinical features are diarrhoea, abdominal pain and fever. Imaging can depict signs of colitis on CT, as well as its complications. Colitis is a significant clinical complication that has the highest mortality of all immune-related adverse events, and prolonged time to diagnosis and management is associated with poor outcomes.[21,24] In the setting of an acute abdomen, it may exclude bowel perforation, obstruction and toxic megacolon.

#### **Pancreatitis and Hepatitis**

Pancreatitis and hepatitis are rare gastrointestinal complications with nonspecific CT findings.[21]

#### Meningitis, Encephalitis and Guillan Barre Syndrome

The incidence of neurological adverse effects is 12% to 3.8%, with less than 1% of them having headache, encephalopathy, meningitis and Guillan Barre syndrome.[21,25]

In conclusion, the role of immunotherapy in treating patients with cancer continues to expand. Therefore, it is essential that radiologists and other providers have a thorough understanding of the novel response criteria developed to evaluate these patients. In addition, because a wide variety of immune-related adverse events may affect patients who receive immunotherapy, the prompt identification and reporting of such side effects are imperative.

**Peer-review:** Externally peer-reviewed.

Conflict of Interest: I have no conflict of interest.

Financial Support: I have no financial support.

#### References

- Seymour L, Bogaerts J, Perrone A, Ford R, Schwartz LH, Mandrekar S, et al. iRECIST: guidelines for response criteria for use in trials testing immunotherapeutics. Lancet Oncol 2017;18(3):143–52.
- Calandri M, Solitro F, Angelino V, Moretti F, Veltri A. The role of radiology in the evaluation of the immunotherapy efficacy. J Thorac Dis 2018;10(Suppl 13):1438–46.
- 3. Wolchok JD, Hoos A, O'Day S, Weber JS, Hamid O, Lebbé C, et al. Guidelines for the evaluation of immune therapy activity in solid tumors: immune-related response criteria. Clin Cancer Res 2009;15(23):7412–20.
- Nishino M, Giobbie-Hurder A, Gargano M, Suda M, Ramaiya NH, Hodi FS. Developing a common language for tumor response to immunotherapy: immune-related response criteria using unidimensional measurements. Clin Cancer Res 2013;19(14):3936–43.
- 5. Hodi FS, Ballinger M, Lyons B, Soria JC, Nishino M, Tabernero J, et al. Immune-Modified Response Evaluation Criteria In Solid Tumors (imRECIST): Refining

Guidelines to Assess the Clinical Benefit of Cancer Immunotherapy. J Clin Oncol 2018;36(9):850–8.

- Borcoman E, Kanjanapan Y, Champiat S, Kato S, Servois V, Kurzrock R, et al. Novel patterns of response under immunotherapy. Ann Oncol. 2019;30(3):385–96.
- Chiou VL, Burotto M. Pseudoprogression and Immune-Related Response in Solid Tumors. J Clin Oncol 2015;33(31):3541–3.
- Borcoman E, Nandikolla A, Long G, Goel S, Le Tourneau C. Patterns of Response and Progression to Immunotherapy. Am Soc Clin Oncol Educ Book 2018;38:169–78.
- Hodi FS, Hwu WJ, Kefford R, Weber JS, Daud A, Hamid O, et al. Evaluation of Immune-Related Response Criteria and RECIST v1.1 in Patients With Advanced Melanoma Treated With Pembrolizumab. J Clin Oncol 2016;34(13):1510–7.
- 10. Champiat S, Dercle L, Ammari S, Massard C, Hollebecque A, Postel-Vinay S, et al. Hyperprogressive Disease Is a New Pattern of Progression in Cancer Patients Treated by Anti-PD-1/PD-L1. Clin Cancer Res 2017;23(8):1920–28.
- Kato S, Goodman A, Walavalkar V, Barkauskas DA, Sharabi A, Kurzrock R. Hyperprogressors after Immunotherapy: Analysis of Genomic Alterations Associated with Accelerated Growth Rate. Clin Cancer Res 2017;23(15):4242–50.
- 12. Francisco LM, Sage PT, Sharpe AH. The PD-1 pathway in tolerance and autoimmunity. Immunol Rev 2010;236:219–42.
- 13. Koyama S, Akbay EA, Li YY, Herter-Sprie GS, Buczkowski KA, Richards WG, Gandhi L, et al. Adaptive resistance to therapeutic PD-1 blockade is associated with upregulation of alternative immune checkpoints. Nat Commun 2016;7:10501.
- 14. Ferrara R, Mezquita L, Texier M, Lahmar J, Audigier-Valette C, Tessonnier L, et al. Hyperprogressive Disease in Patients With Advanced Non-Small Cell Lung Cancer Treated With PD-1/PD-L1 Inhibitors or With Single-Agent Chemotherapy. JAMA Oncol 2018;4(11):1543–52.
- 15. Saâda-Bouzid E, Defaucheux C, Karabajakian A, Coloma VP, Servois V, Paoletti X, et al. Hyperprogression during anti-PD-1/PD-L1 therapy in patients with

recurrent and/or metastatic head and neck squamous cell carcinoma. Ann Oncol 2017;28(7):1605–11.

- 16. Carter BW, Halpenny DF, Ginsberg MS, Papadimitrakopoulou VA, de Groot PM. Immunotherapy in Non-Small Cell Lung Cancer Treatment: Current Status and the Role of Imaging. J Thorac Imaging 2017;32(5):300–12.
- 17. Carter BW, Bhosale PR, Yang WT. Immunotherapy and the role of imaging. Cancer 2018;124(14):2906–22.
- 18. Khoja L, Kibiro M, Metser U, Gedye C, Hogg D, Butler MO, et al. Patterns of response to anti-PD-1 treatment: an exploratory comparison of four radiological response criteria and associations with overall survival in metastatic melanoma patients. Br J Cancer 2016;115(10):1186–92.
- 19. Kataoka Y, Hirano K, Narabayashi T, Hara S, Fujimoto D, Tanaka T, et al. Concordance between the response evaluation criteria in solid tumors version 1.1 and the immune-related response criteria in patients with non-small cell lung cancer treated with nivolumab: a multicenter retrospective cohort study. Cancer Chemother Pharmacol 2018;81(2):333–7.
- 20. Kataoka Y, Hirano K. Which criteria should we use to evaluate the efficacy of immune-checkpoint inhibitors? Ann Transl Med 2018;6(11):222.
- 21. Tang YZ, Szabados B, Leung C, Sahdev A. Adverse effects and radiological manifestations of new immunotherapy agents. Br J Radiol 2019;92(1093):20180164.
- Faje A. Immunotherapy and hypophysitis: clinical presentation, treatment, and biologic insights. Pituitary. 2016 Feb;19(1):82–92.
- 23. Berthod G, Lazor R, Letovanec I, Romano E, Noirez L, Mazza Stalder J, et al. Pulmonary sarcoid-like granulomatosis induced by ipilimumab. J Clin Oncol 2012;30(17):156–9.
- 24. Kim KW, Ramaiya NH, Krajewski KM, Shinagare AB, Howard SA, Jagannathan JP, et al. Ipilimumab-associated colitis: CT findings. AJR Am J Roentgenol 2013;200(5):W468–74.
- 25. Cuzzubbo S, Javeri F, Tissier M, Roumi A, Barlog C, Doridam J, et al. Neurological adverse events associated with immune checkpoint inhibitors: Review of the literature. Eur J Cancer 2017;73:1–8.